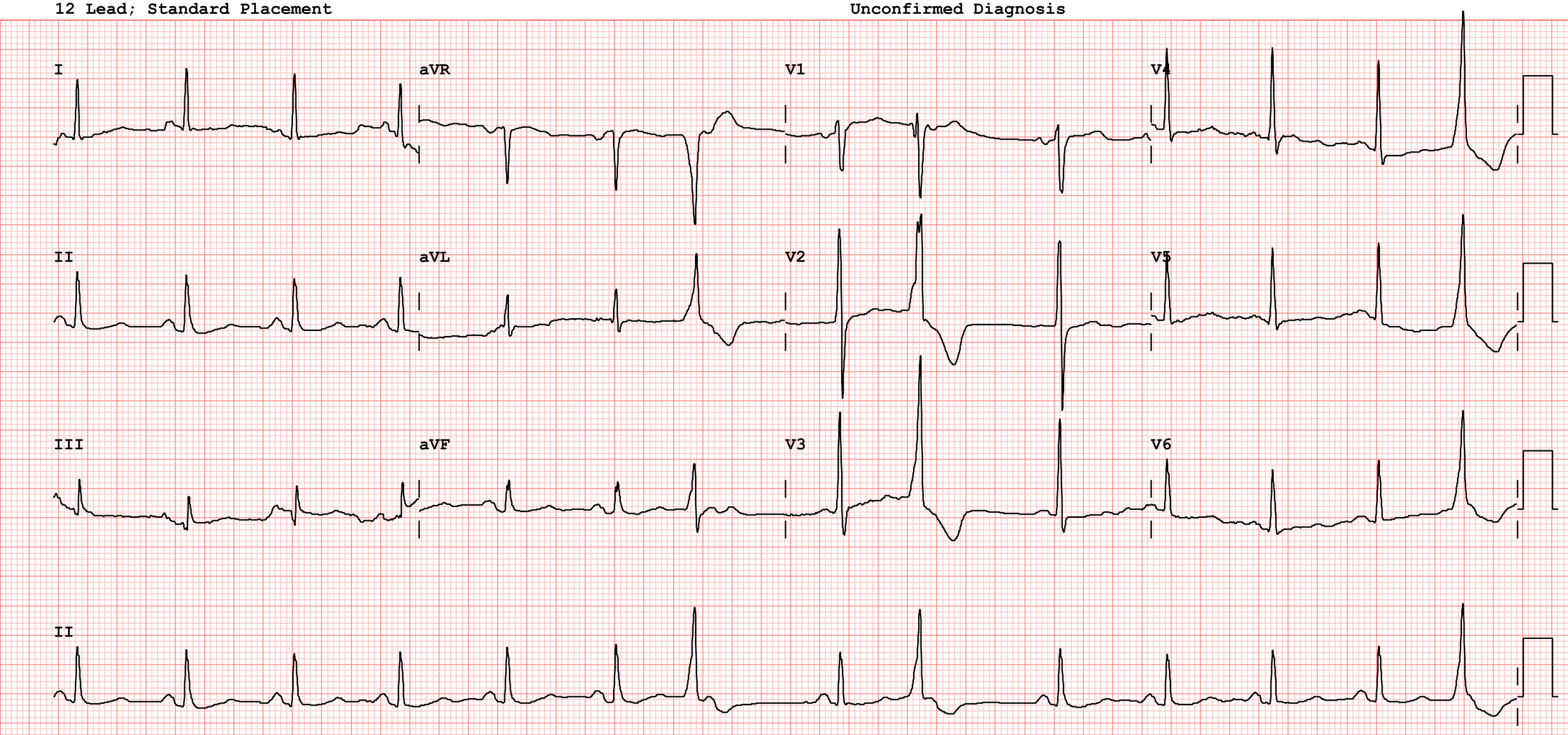
GOLI VEERABHAVANIPRASAD 05/07/2022 11:12:42

66 Years Male SRINIVASA HEART CENTRE,HNK,WGL.

Rate	82	. SINUS RHYTHM	.....normal P axis, V-rate 50- 99
RR	732	. VENTRICULAR BIGEMINY	.....bigeminy string>4 w/ V complexes
PR	150	. CONSIDER LEFT ATRIAL ENLARGEMENT	.....wide or notched P waves
QRSD	97	. ABNORMAL R-WAVE PROGRESSION, EARLY TRANSITION	.....QRS area>0 in V2
QT	403	. NONSPECIFIC T ABNORMALITIES, LATERAL LEADS	.....T <-0.10mV, I aVL V5 V6
QTcB	471		
QTcF	447		
--AXIS--			
P	69		
QRS	44		
T			

- ABNORMAL ECG -

12 Lead; Standard Placement Unconfirmed Diagnosis



Device: Speed: 25 mm/sec Limb: 10 mm/mV Chest: 10.0 mm/mV F 60~ 0.15-150 Hz 100B CL P?